

Induction of Asherman's Syndrome in Rabbit

Sanaz Bazoobandi¹, Nader Tanideh^{1,2}, Farhad Rahmanifar³, Amin Tamadon^{1*}, Mohammadreza Keshtkar¹, Davood Mehrabani¹, Maryam Kasraeian^{4,5}, Omid Koochi-Hosseiniabadi⁶

1- Stem Cell and Transgenic Technology Research Center, Shiraz University of Medical Sciences, Shiraz, Iran

2- Department of Pharmacology, Shiraz Medical School, Shiraz University of Medical Sciences, Shiraz, Iran

3- Department of Basic Sciences, School of Veterinary Medicine, Shiraz University, Shiraz, Iran

4- Perinatology Research Center, Shiraz University of Medical Sciences, Shiraz, Iran

5- Department of Obstetrics & Gynecology, School of Medicine, Shiraz University of Medical Sciences, Shiraz, Iran

6- Laboratory Animal Center, Shiraz University of Medical Sciences, Shiraz, Iran

Abstract

Background: Uterine synechiae or Asherman's syndrome is a condition that can cause infertility. The present experimental study was designed to establish the rabbit as an animal model for human Asherman's syndrome using the endometrial curettage.

Methods: In an experimental study, female adult rabbits (n=18) were randomly divided into intact and ovariectomized groups. One third of caudal part of both uteri was submitted to traumatic endometrial curettage. One group was simultaneously ovariectomized. The intact rabbits were artificially induced ovulation during 10 days after surgery. One third of cranial part of both uteri was selected as the control. Synechiae occurring, luminal area/total area (LA/TA), endometrial area/total area (EA/TA), myometrial and perimetrial area/total area (MPA/TA), endometrial area/uterine wall area (EA/UWA), and myometrial and perimetrial area/uterine wall area (MPA/UWA) ratios of both uteri in six subdivided groups (n=6) were analysed in curetted and intact control parts. On days 15, 30 and 45 following surgery by two-way ANOVA and LSD test (p<0.05).

Results: Histopathologic findings showed significant epithelial damage together with significant inflammatory reaction in the intact curettage group. The LA/TA ratios of the intact curettage group on days 15 and 45 were more than the intact control group on day 15. The EA/TA ratio of the intact curettage group on day 30 was less than the intact control group on day 30.

Conclusion: Uterine fibrosis was observed in intact curettage group, and this modified animal model showed a pathogenesis condition similar to intrauterine adhesions observed in human.

Keywords: Animal model, Asherman's syndrome, Rabbit, Uterine synechia.

To cite this article: Bazoobandi S, Tanideh N, Rahmanifar F, Tamadon A, Keshtkar MR, Mehrabani D, et al. Induction of Asherman's Syndrome in Rabbit. *J Reprod Infertil.* 2016;17(1):10-16.

* Corresponding Author:
Amin Tamadon, Stem Cell
and Transgenic
Technology Research
Center, Shiraz University
of Medical Sciences,
Neshat Ave., Shiraz, Iran,
Postal code: 71348-74478
E-mail:
amintamaddon@yahoo.
com

Received: Oct. 17, 2014

Accepted: Mar. 16, 2015

Introduction

Uterine synechiae or Asherman's syndrome is a condition which can cause infertility, menstrual abnormalities, and recurrent pregnancy losses that occurs due to a partial or complete closure of the uterine cavity and/or the cervical canal (1). Moreover, this obliteration may be a direct outcome of surgical endometrial lesions of a gravid uterus such as uterine curettage, placental products depletion in the postpartum period, cesarean

section or uterine devascularization in cases of severe postpartum hemorrhage (2-4). Asherman's syndrome may be induced due to a trauma of nongravid uterine cavity such as diagnostic curettage, hysteroscopic surgery, including myomectomy, polypectomy and endometrial ablation (5, 6). The true prevalence of Asherman's syndrome is unclear due to underdiagnosis. It is estimated to affect 1.5% of women undergoing a hysterosal-

pingogram; between 5% and 39% of women with recurrent miscarriage; and up to 40% of patients who have undergone repeat dilation and curettage for retained products of conception following pregnancy (7). The exact mechanism of synechiae formation, high interindividual variability for the onset of intrauterine adhesions, unknown influence of gravidity on synechiae formation and effective preventive treatments for the problem are the issues that highlight the need for having experimental animal models to explain synechiae pathogenesis, its prevention and treatment.

Presence of two completely separate uterine horns with two cervixes and the largest bicornuate uterus among laboratory animals made the rabbit an appropriate model for simultaneous evaluation of control and treatment group in an individual case. However, in human and most domestic mammals, ovulation takes place at regular intervals; the female rabbit ovulation will occur non-spontaneously, therefore, they do not have an estrous cycle with regular periods of heat. Rabbits are considered to be in estrus more or less permanently and their ovulation occurs only after mating. Therefore, the poly-estrous characteristic of rabbits probably allows the uterine endometrium to be restored shortly after the traumatic curettage of the uterus. However, removing this effect may allow the rabbit uterine endometrium to grow. In addition, pseudo-pregnancy which is caused by liberation of unfertilized ova is another physiologic trait of rabbit lasting 15 to 18 days. During pseudopregnancy period, corpus luteum and uterus develop as in an ordinary pregnancy (8). The human uterus displays some idiosyncrasies compared to other mammals: 1) a uterine muscle with an apparent thickness can only be observed in some of higher order primates; 2) the high-regeneration frequency of the endometrium, due to monthly menstrual menses, is also quite specific to human species. In theory, the macaque would be an ideal model, but it would raise ethical concerns and also the considerable additional cost is not negligible. Based on these characteristics, Khrouf et al.'s (9) model was modified in this study to create a rabbit model of intrauterine adhesions.

Methods

Animals: Eighteen female adult healthy New Zealand white rabbits (*Oryctolagus cuniculus*) weighing 3500-4000 g were randomly selected and kept in the Center of Comparative and Experimental Medicine, Shiraz University of Medical Sciences,

Shiraz, Iran. They were housed in the condition of $20\pm 2^{\circ}\text{C}$ temperature, humidity 60%, and 12 hr light/dark cycle. They had free access to food and water. Carrot and parsley were added to their food for better supplementation. Rabbits were randomly divided into intact and ovariectomized groups.

Surgical procedure: One third of caudal part of both uteri of all rabbits was submitted to traumatic endometrial curettage. Briefly, they were anesthetized and sedated with a single intramuscular (IM) dose of a combination of ketamine 10% (35-40 mg/kg, AlfasanTM, Netherlands), and xylazine (3-5 mg/kg, MerkTM, Germany) after pre-operative overnight fasting. Following laparotomy, the pelvic region was examined in order to exclude any animal with macroscopic abnormality which may interfere with fertility. Five-mm long incisions were performed on the right and left uteri. Incisions were located beyond the cervix (Figure 1A). Four-cm curettage of the endometrium was performed with a scalpel through these incisions on the half part of endometrium which was in front of the incision (Figure 1B). Whole thickness of endometrium was removed and it was continued until observation of bleeding as an indicator of completion of curettage. Then, uteri were repaired with 4-0 vicryl sutures, abdominal muscles were sutured using 3-0 vicryl and the skin was closed with 2-0 silk sutures. At the end of the operation, rabbits received flunixin meglumine (0.2 mg/kg, IM, Caspian-TaminTM, Iran) immediately and then every 24 hr at 3 doses. Penstrep-400 (NasrTM, Iran, IM) was injected as an antimicrobial, just after the operation and continued for 3 days.

Grouping of the rabbits is summarized in table 1. Nine rabbits (18 uteri) were simultaneously ovariectomized. The intact rabbits of the second group (n=9) were artificially induced ovulation with va-

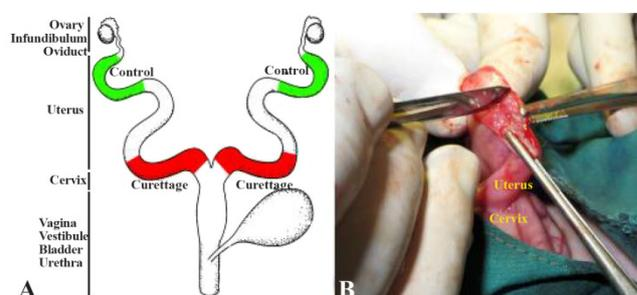

Figure 1. A) Schematic illustration of the rabbit uteri. Red marks show incision and curettage sites of the two uteri and green marks show the control sampled sites. B) Surgical procedure of intrauterine curettage of the right rabbit uterus using a scalpel

Table 1. Groups of the present study for induction of human Asherman's syndrome in rabbit model

Days of sampling	Number of rabbits (uterus)	Uterus of intact group		Uterus of ovariectomized group	
		Cranial part (Control)	Caudal part (Curetting)	Cranial part (Control)	Caudal part (Curetting)
15	6 (12)	6 samples	6 samples	6 samples	6 samples
30	6 (12)	6 samples	6 samples	6 samples	6 samples
45	6 (12)	6 samples	6 samples	6 samples	6 samples

ginal stimulation using a plastic rod during 10 days after surgery. Rabbits were sacrificed with a high dose of pentobarbitone (1 g, Specia™, France) at various times following surgery (days 15, 30 and 45). One third of caudal part of both uteri as curetted and one third of cranial part of both uteri as control and ovaries of intact rabbits were immersion fixed for two weeks in 10% formalin buffer.

Histopathology: The segments of uteri were embedded in paraffin after fixation and histopathologic sections were made from each block. The 5 μm thickness sections were stained with hematoxylin and eosin and green Masson's trichrome to analyze histopathologic damages following curettage and the evolution of the regeneration process with passage of time. Hematoxylin and eosin stain slides were visualized and photographed on light microscope (Olympus, Japan) equipped with an adjusted digital camera (Dino-Eye, Taiwan). Lumen area, endometrial area and total area of the uterus were measured using Dinocapture 2.0 software (Dino-Eye, Taiwan; Figure 2). The proportion of damaged endometrial luminal epithelium were estimated by calculation of different indices (Table 2) of both uteri in six subdivided groups (n=6). Synechiae occurring, inflammatory elements and histopathologic changes in time were evaluated in curettage and intact control parts by evaluation of Masson's trichrome slides.

Figure 2. Lumen area, A: endometrial area; B: and total area (A+B+C) of the uterine (Masson's trichrome) sections were measured using Dinocapture 2.0 software

Table 2. Histopathologic indices for evaluation of curetted and control uterus in intact and ovariectomized groups for induction of human Asherman's syndrome in rabbit model

Indices	Abbreviations
Lumen area/total horn area ratio	LA/THA
Endometrial area/total horn area ratio	EA/THA
Myometrial and perimetrial area/total horn area ratio	MPA/THA
Endometrial area/uterine wall area ratio	EA/UWA
Myometrial and perimetrial area/uterine wall area ratio	MPA/UWA

Ethical considerations: This experimental prospective study was approved by the Ethics Committee for Animal Experiments in Shiraz University of Medical Sciences, Shiraz, Iran code number # 92-01-85-6951.

Statistical analysis: The means and standard error (SE) of ratio of LA/THA, EA/THA, MPA/THA, EA/UWA and MPA/THA were subjected to Kolmogorov-Smirnov test of normality and at each date (day 15, 30 and 45) were analyzed by two-way ANOVA (SPSS for Windows, version 11.5, SPSS Inc, Chicago, Illinois), and post-hoc test was performed by LSD test. The p-value of less than 0.05 was considered statistically significant. Group means and their SE are reported in the graphs (GraphPad Prism version 5.01 for Windows, GraphPad software Inc., San Diego, CA, USA).

Results

All rabbits had no postoperative complications. After autopsy, complete lumen obstruction of curettage site of two uterine horns was induced hydrometra (Figure 3A). Histopathologic findings showed significant epithelial damage together with significant inflammatory reaction in the intact and ovariectomized curettage groups (Figures 3B, 3C, 3E, and 3F) in comparison with the control groups (Figures 3D and 3G). Furthermore, ovarian sections in the intact groups with corpus lutea did not

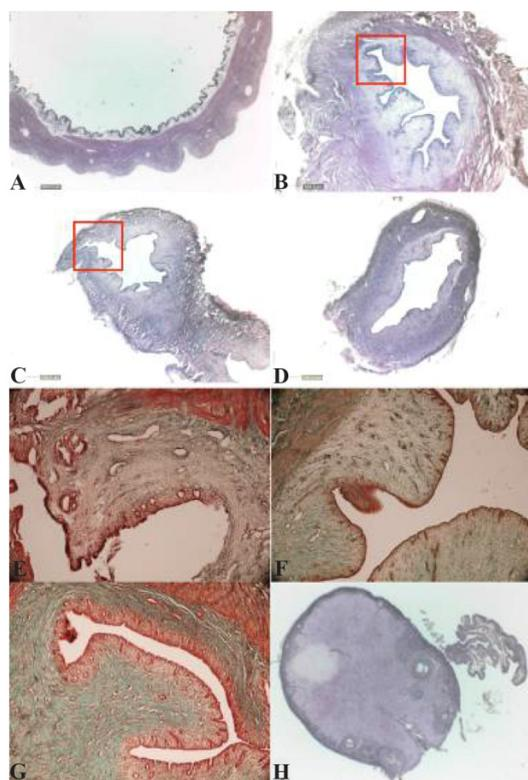

Figure 3. A: Complete lumen obstruction of curettage site of uterus induced hydrometra in two uteri (hematoxylin and eosin). B: Intact and C: Ovariectomized groups' endometrial damage in the site of curettage (hematoxylin and eosin). D: Control ovariectomized group uterine horn section (hematoxylin and eosin). E: Endometrial section of ovariectomized curettage group (Masson's trichrome). F: Endometrial section of intact curettage group (Masson's trichrome). G: Endometrial section of intact control group (Masson's trichrome). H: Presence of corpus lutea in ovarian section of intact group (hematoxylin and eosin)

have secondary or tertiary follicles which confirmed pseudo-pregnancy induction (Figure 3H).

Uterine LA/THA ratios of intact curettage group on days 15 and 45 were more than the intact control group on day 15 ($p=0.002$ and $p=0.049$, respectively, Figure 4A). Furthermore, uterine LA/THA ratios of intact curettage group was more than the ovariectomized curettage group on day 15 ($p<0.05$, Figure 4A). Moreover, EA/THA ratio of the intact curettage group on day 30 was less than the intact control group on day 30 ($p=0.036$, Figure 4B). EA/THA ratio of the intact control group was more than the ovariectomized control group on day 30 ($p=0.034$, Figure 4B). In addition, MPA/THA ratio did not change during the period of study in both groups of intact and ovariectomized (Figure 4C). EA/UWA ratio and MPA/UWA ratio did not change during the period of

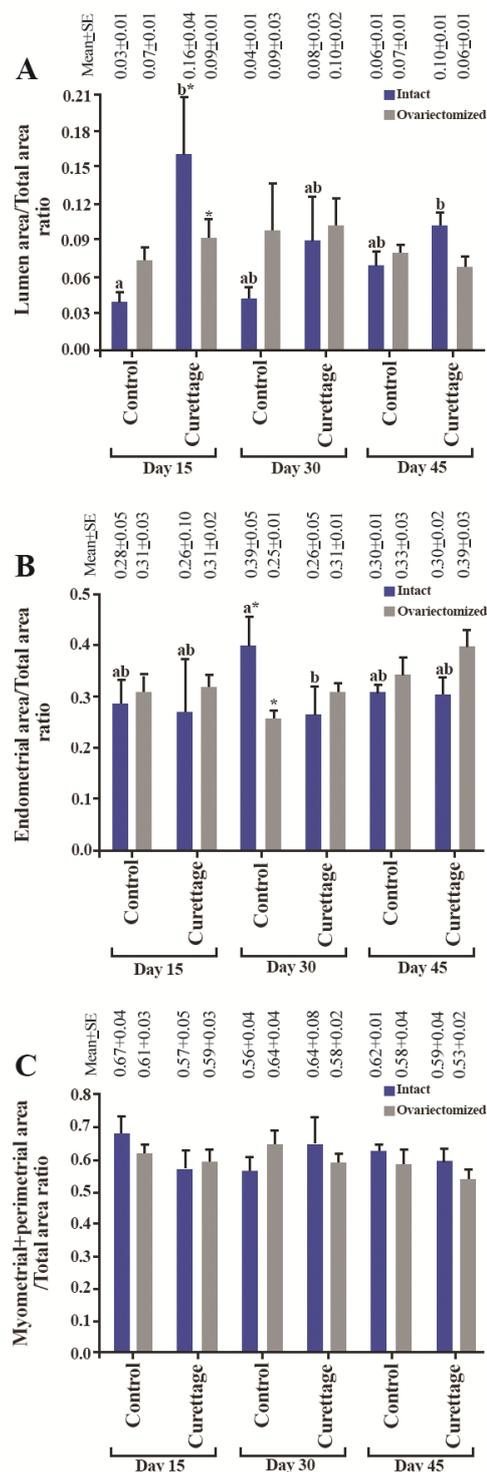

Figure 4. Mean and standard error of histopathologic indices of curretted and control uterus in rabbits in intact and ovariectomized groups, 15, 30, and 45 days after Asherman's syndrome induction. A: Lumen area/total area ratio; B: Endometrial area/total area ratio; C: Myometrial and perimetrial area/total area ratio. a, b: Different letters show significant differences between different days in the same group of intact or ovariectomized ($p<0.05$). Asterisks show significant differences between different groups of intact and ovariectomized on the same days ($p<0.05$)

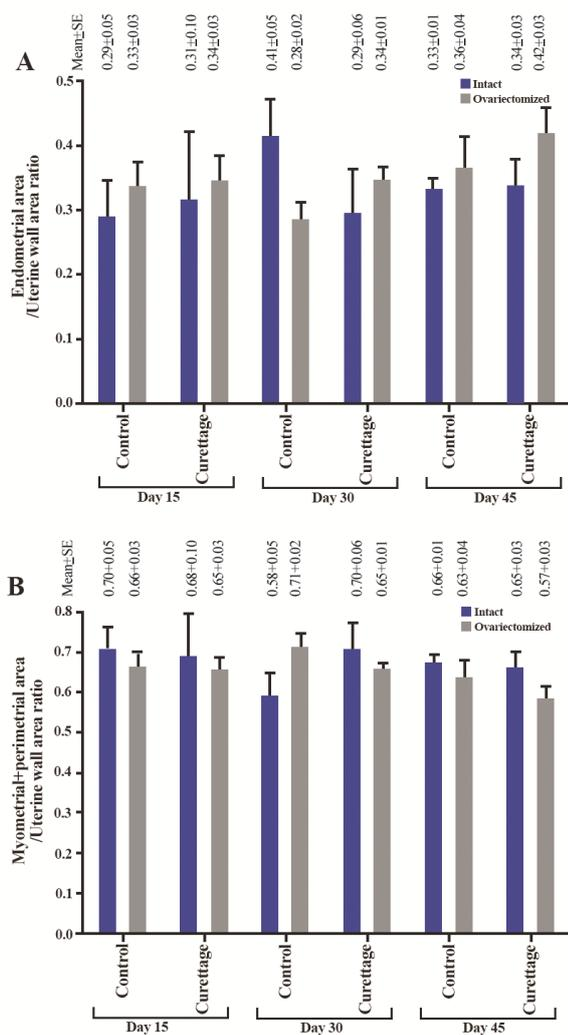

Figure 5. Mean and standard error of histopathologic indices of curetted and control uterus in rabbits in intact and ovariectomized groups, 15, 30, and 45 days after Asherman's syndrome induction. A: Endometrial area/uterine wall area ratio, C: Myometrial and perimetrial area/uterine wall area ratio

study in the both groups of intact and ovariectomized (Figures 5A and 5B).

Discussion

The present study was performed to create an animal model of postoperative synechiae based on the endometrial curettage, a true clinical situation in rabbits. The examination of the uterine sections in the intact and ovariectomized rabbits showed that curettage was effective for endometrial destruction during 15 and 30 days after induction. However, histopathologic examination on day 45 demonstrated a partial regeneration of endometrium especially in the ovariectomized group. In addition, a significant increase in lumen surface on

day 15 in the intact group with a lower simple columnar epithelium compared to the control was observed. Ovariectomy interrupts the effect of ovarian cycle on healing and regeneration of endometrium and therefore, fibroblasts gain enough time to proliferate in the curetted endometrium. However, with ovariectomy, the uterine size rapidly regressed and different ratios were used to evaluate the exact effect of curettage on synechiae induction. Moreover, the intact curetted rabbits were vaginally stimulated using a plastic rod to induce pseudo-pregnancy. Presence of corpus lutea on the ovaries of pseudo-pregnant intact curetted rabbits and ovariectomy of the ovariectomized group prevented the effect of estrous cyclic changes on endometrial decline and growth which may omit the curettage effect.

Preserving fertility after endouterine surgery is a great concern for clinicians and synechiae is considered as a postoperative complication which, in some cases, may be hard to treat (10). Although it usually occurs following curettage of the pregnant or recently pregnant uterus, any uterine surgery, trauma or infection, particularly after pregnancy when estradiol levels are low, can lead to synechiae (10, 11). In contrast with these great interests, little is currently known about the process of synechiae formation and its physiopathology, while this could help in developing effective preventive treatments. For these considerations, creating an animal model is essential because it represents a tool for the description of time-related histopathologic changes after endouterine trauma. Moreover, since causal relationship between endometrial surgery and infertility has been established based on retrospective studies (12-14), synechiae induction in an animal model may allow further investigations of this relationship.

In contrast with the high number of publications using animal models for intraperitoneal adhesions (15-17), intrauterine adhesions (IUAs) are rarely investigated or described in animals. Spontaneous IUAs were also reported with 9% frequency in a unique retrospective study of 87 hypofertile mares (18). However, to the best of our knowledge, there are four studies for induction of IUAs in experimental rabbit model (9, 19-21). In three of them, a traumatic curettage of the endometrium in rabbits were pretreated with estrogens (19) progesterone (20) or without pretreatment (21). None of these experimentations succeeded in creating IUAs and the authors report a complete regeneration of endometrium on day 7 of the surgery. Khrouf et al.

(9) also evaluated the rabbit as an experimental model of Asherman's syndrome and tried to induce synechiae using traumatic curettage as a trigger mechanism. In their model as a first attempt in induction of this disease in animal model, no synechiae have been observed after traumatic endometrial curettage and examinations on days 7, 15 and 30 demonstrated a complete regeneration of endometrium (9). Despite the fact that those studies failed to create synechiae using curettage, the endometrial curettage was used in the present study as it is a frequent procedure in routine gynecological activity. The present study has two modifications compared to the previous ones in rabbit model: 1) reducing the endometrial proliferation by deletion or fixation of ovarian hormone effects (pseudo-pregnancy or ovariectomy) and 2) the method of histopathology evaluation using uterine layers ratios which could demonstrate uterine defects. In contrast with previous findings, intrauterine fibrosis was revealed using curettage and the present study demonstrate an increased lumen surface probably due to a low endometrial thickness.

Other surgical approaches such as endometrial destruction by cryosurgery or chemical aggression had no success (22, 23). Finally, a two-step procedure including subcutaneous graft of sponge and its insertion into the uterine horn after three weeks was performed in rats, rabbits, monkeys and humans. With this model, total IUAs were obtained which showed that fibroblast has a major role in Asherman's syndrome pathology (24). However, this procedure is not comparable to clinical situations leading to Asherman's syndrome, because these "synechiae" are probably a simple immunological reaction against a foreign body and unhelpful for clinical purposes. Our results are in concordance with Schenker's experimentation using curettage (21) and despite significant endometrial destruction, a partial regeneration of endometrium especially in ovariectomized group was observed on day 45.

Existence of some correlation between histopathologic morphology of endometrium and its functional aspect as shown in this study suggests the benefit of histopathologic examination to predict IUAs. The idea that implantation and pregnancy is associated with immune suppression has created a myth of pregnancy as a state of immunological weakness (25). However, inflammation impact on implantation remains unclear; while some publications report negative impact of in-

flammation (26, 27), other authors have shown that a local injury of the endometrium induced an inflammatory response that promotes successful implantation (11, 28, 29). This model allowed an evaluation of histopathology for appreciation of endometrial function and also demonstrates the potential impact of curettage on endometrial structure, regeneration and fertility.

Conclusion

In conclusion, a model of Asherman's syndrome was proposed in the rabbit and uterine fibrosis was observed in the intact curettage group. Therefore, this modified model, pseudo-pregnant curetted uterus, represents a pathogenesis condition in the rabbit similar to IUAs observed in the human and will help in our understanding of the physiopathology of Asherman's syndrome.

Acknowledgement

This work was supported by Vice-Chancellor of Research and Technology, Shiraz University of Medical Sciences. Grant no. 92-01-85-6951.

Conflict of Interest

There is no conflict of interest.

References

1. Asherman JG. Traumatic intrauterine adhesions and their effects on fertility. *Int J Fertil.* 1957;2(1): 49-61.
2. Tam WH, Lau WC, Cheung LP, Yuen PM, Chung TK. Intrauterine adhesions after conservative and surgical management of spontaneous abortion. *J Am Assoc Gynecol Laparosc.* 2002;9(2):182-5.
3. Westendorp IC, Ankum WM, Mol BW, Vonk J. Prevalence of Asherman's syndrome after secondary removal of placental remnants or a repeat curettage for incomplete abortion. *Hum Reprod.* 1998;13(12):3347-50.
4. Roman H, Sentilhes L, Cingotti M, Verspyck E, Marpeau L. Uterine devascularization and subsequent major intrauterine synechiae and ovarian failure. *Fertil Steril.* 2005;83(3):755-7.
5. Yu D, Li TC, Xia E, Huang X, Liu Y, Peng X. Factors affecting reproductive outcome of hysteroscopic adhesiolysis for Asherman's syndrome. *Fertil Steril.* 2008;89(3):715-22.
6. Yu D, Wong YM, Cheong Y, Xia E, Li TC. Asherman syndrome--one century later. *Fertil Steril.* 2008;89(4):759-79.
7. Vancaillie TG, Garad R. Asherman's syndrome. *Aust Nurs J.* 2013;20(8):34-6.

8. Gonzalez-Mariscal G, Gallegos JA. The maintenance and termination of maternal behavior in rabbits: involvement of suckling and progesterone. *Physiol Behav.* 2014;124:72-6.
9. Khrouf M, Morel O, Hafiz A, Chavatte-Palmer P, Fernandez H. Evaluation of the rabbit as an experimental model for human uterine synechia. *J Hum Reprod Sci.* 2012;5(2):175-80.
10. March CM. Management of Asherman's syndrome. *Reprod Biomed Online.* 2011;23(1):63-76.
11. Alawadhi F, Du H, Cakmak H, Taylor HS. Bone Marrow-Derived Stem Cell (BMDSC) transplantation improves fertility in a murine model of Asherman's syndrome. *PLoS One.* 2014;9(5):e96662.
12. Cenksoy PO, Ficiocioglu C, Yesiladali M, Kizilkale O. The diagnosis and management of Asherman's syndrome developed after cesarean section and reproductive outcome. *Case Rep Obstet Gynecol.* 2013;2013:450658.
13. Schenker JG, Margalioth EJ. Intrauterine adhesions: an updated appraisal. *Fertil Steril.* 1982;37(5):593-610.
14. de Ziegler D, Borghese B, Chapron C. Endometriosis and infertility: pathophysiology and management. *Lancet.* 2010;376(9742):730-8.
15. Harris ES, Morgan RF, Rodeheaver GT. Analysis of the kinetics of peritoneal adhesion formation in the rat and evaluation of potential antiadhesive agents. *Surgery.* 1995;117(6):663-9.
16. Ward BC, Panitch A. Abdominal adhesions: current and novel therapies. *J Surg Res.* 2011;165(1):91-111.
17. Lalountas MA, Ballas KD, Skouras C, Asteriou C, Kontoulis T, Pissas D, et al. Preventing intraperitoneal adhesions with atorvastatin and sodium hyaluronate/carboxymethylcellulose: a comparative study in rats. *Am J Surg.* 2010;200(1):118-23.
18. Bracher V, Mathias S, Allen WR. Videoendoscopic evaluation of the mare's uterus: II. Findings in subfertile mares. *Equine Vet J.* 1992;24(4):279-84.
19. Schenker JG, Polishuk WZ, Sacks MI. Regeneration of the endometrium in rabbits after curettage. I. Pretreatment with estrogens. *J Reprod Med.* 1973;11(2):43-8.
20. Schenker JG, Polishuk WZ, Sacks MI. Regeneration of the endometrium in rabbits after curettage. II. Pretreatment with progesterone. *J Reprod Med.* 1973;11(2):49-57.
21. Schenker JG, Sacks MI, Polishuk WZ. Regeneration of rabbit endometrium following curettage. *Am J Obstet Gynecol.* 1971;111(7):970-8.
22. Schenker JG, Polishuk WZ. Regeneration of rabbit endometrium after cryosurgery. *Obstet Gynecol.* 1972;40(5):638-45.
23. Schenker JG, Polishuk WZ. Regeneration of rabbit endometrium following intrauterine instillation of chemical agents. *Gynecol Invest.* 1973;4(1):1-13.
24. Polishuk WZ, Schenker JG. Induction of intrauterine adhesions in the rabbit with autogenous fibroblast implants. *Am J Obstet Gynecol.* 1973;115(6):789-94.
25. Mor G, Cardenas I, Abrahams V, Guller S. Inflammation and pregnancy: the role of the immune system at the implantation site. *Ann N Y Acad Sci.* 2011;1221:80-7.
26. Mor G, Cardenas I. The immune system in pregnancy: a unique complexity. *Am J Reprod Immunol.* 2010;63(6):425-33.
27. Collins MK, Tay CS, Erlebacher A. Dendritic cell entrapment within the pregnant uterus inhibits immune surveillance of the maternal/fetal interface in mice. *J Clin Invest.* 2009;119(7):2062-73.
28. Le Bouteiller P, Piccinni MP. Human NK cells in pregnant uterus: why there? *Am J Reprod Immunol.* 2008;59(5):401-6.
29. Birnberg T, Plaks V, Berkutzi T, Mor G, Neeman M, Dekel N, et al. Dendritic cells are crucial for decidual development during embryo implantation. *Am J Reprod Immunol.* 2007;57:342.